Animal Health Center
Ветеринарна лікарня
VELES
"Велес"
тел.+38 (048)760 12 79
e-mail:zooveles@yandex.ua

Animal Health Center «Veles»
Levanevskogo 5, Odessa, 65038, Ukraine
tel. +38-048-7601272, lic.# АД 036118

Сведения о животном Pet Information

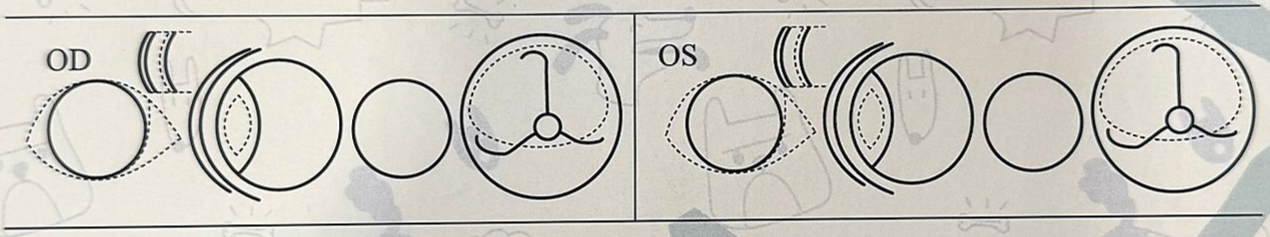
имя name	Kahn-Canary Koto Ben	**владелец** owner	Ushan Olena
порода breed	golden retriever	**микрочип** microchip	900085000168918
пол sex	male	**тату** tattoo	—
дата рождения date of birth	15.06.2019	**родословная** pedigree	UKU.0430024

Заключение о состоянии глаз собаки
Certificate of eye examination

«10» 01 2022

Conclusion is valid for 12 months

Methods
- ☑ direct ophthalmoscope
- ☐ undirect ophthalmoscope
- ☐ gonioscope
- ☐ funduscamera
- ☑ tonometry
- ☑ others



	palpebrae	eye ball	cornea	iris	lens	vitreo	fundus
normal	✓	✓	✓	✓	✓	✓	✓
pathology							
tests							

Conclusion Animal is ☑ health ☐ unproved health ☐ not health

Clinical signs of ophthalmic pathology:

normal		unproved	pathology
☑	mycrophtalm	☐	☐
☑	palpebrae's aplasia (coloboma)	☐	☐
☑	atrezia lacrimal punctum	☐	☐
☑	pupilar membrana (perseverens)	☐	☐
☑	glaucoma	☐	☐
☑	entropion	☐	☐
☑	ectropion	☐	☐

normal		unproved	pathology
☑	trichiasis	☐	☐
☑	districhiasis	☐	☐
☑	corneal distrophy	☐	☐
☑	cataracta	☐	☐
☑	lens lucsation	☐	☐
☑	pigment retinal atrophy	☐	☐
☑	retinal detachment	☐	☐
☑	nervus opticus atrophy	☐	☐

ВЕТЕРИНАРНАЯ КЛИНИКА
Т. 7601272 "ВЕЛЕС"
ОДЕССА, ЛЕВАНЕВСКОГО 5
ФОП ОЛЕКСЕНКО Р.В.

PHd, MD ophthalmology — Dina Tereschenko

Head of Animal health center, VD — Roman Oleksenko